# THE OSTEOPOROTIC DEPRESSION-FRACTURE OF THE KNEE

The modified « Eric E Jonhson » procedure





Prof Matt Ollivier
Dr. Kris Kley





# Disclosures

Consulting surgeon Newclip, Stryker, Arthrex

### FROM TRAUMA TO POST TRAUMA

> Int Orthop. 2016 Sep;40(9):1961-6. doi: 10.1007/s00264-015-3047-5. Epub 2015 Nov 14.

# Balloon tibioplasty for reduction of depressed tibial plateau fractures: Preliminary radiographic and clinical results

```
Matthieu Ollivier <sup>1 2</sup>, Marco Turati <sup>1 2 3</sup>, Maxime Munier <sup>1 2</sup>, Alexandre Lunebourg <sup>1 2</sup>, Jean-Noel Argenson <sup>1 2</sup>, Sebastien Parratte <sup>4 5</sup>

Affiliations + expand

PMID: 26566641 DOI: 10.1007/s00264-015-3047-5
```

> Int Orthop. 2018 Dec;42(12):2915-2923. doi: 10.1007/s00264-018-3926-7. Epub 2018 Apr 7.

Fixation augmentation using calcium-phosphate bone substitute improves outcomes of complex tibial plateau fractures. A matched, cohort study

```
Matthieu Ollivier <sup>1 2 3</sup>, Yassine Bulaïd <sup>4 5 6</sup>, Christophe Jacquet <sup>4 5 6</sup>, Sebastien Pesenti <sup>4 5 6</sup>, Jean-Noel Argenson <sup>4 5 6</sup>, Sebastien Parratte <sup>4 5 6</sup>

Affiliations + expand

PMID: 29627848 DOI: 10.1007/s00264-018-3926-7
```

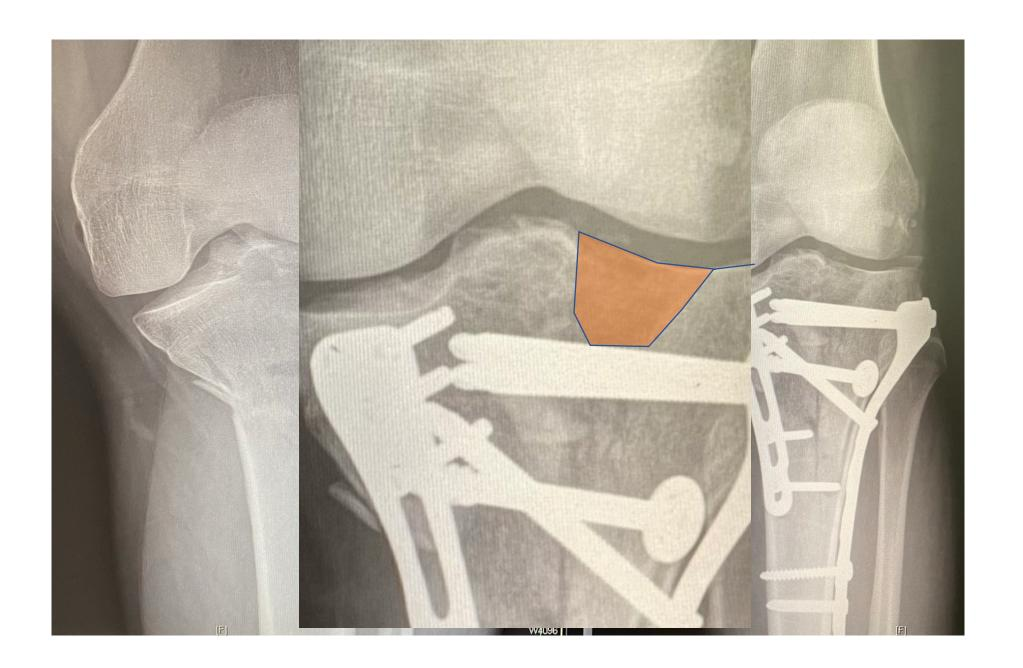

### Korrekturosteotomie bei lateraler Tibiakopfimpression und Valgusfehlstellung

## Correction of Lateral Tibial Plateau Depression and Valgus Malunion of the Proximal Tibia

René K. Marti<sup>1, 2</sup>, Gino M.M.J. Kerkhoffs<sup>1, 3</sup>, Maarten V. Rademakers<sup>1</sup>

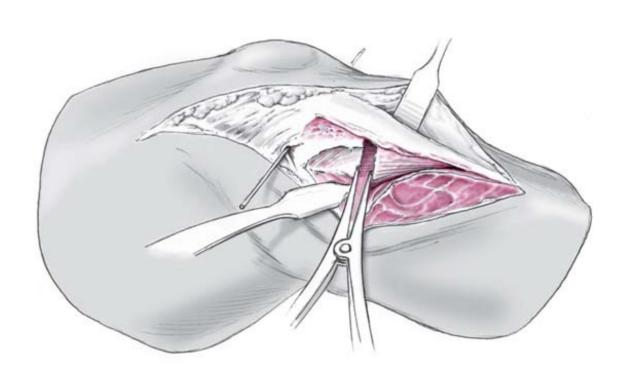

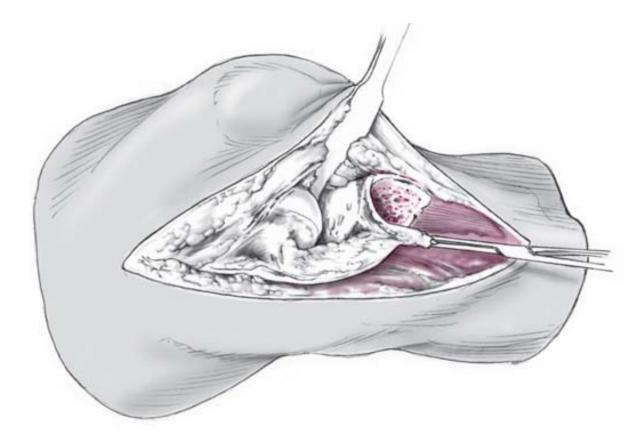





SYMPOSIUM: TSCHERNE FESTSCHRIFT

#### **Surgical Technique**

Tscherne-Johnson Extensile Approach for Tibial Plateau Fractures

Eric E. Johnson MD, Stephen Timon MD, Chukwunenye Osuji MD

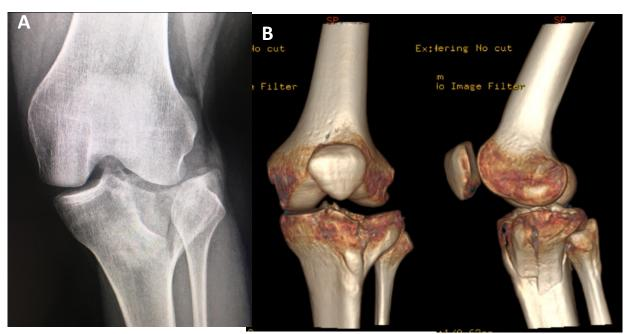

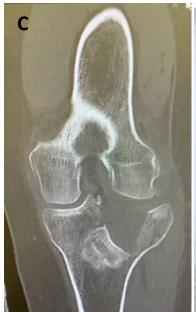

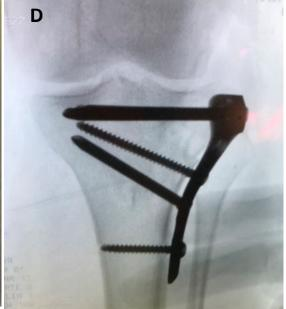

### Tibial Plateau is a Flat Tire

#### Courtesy E.Johnson

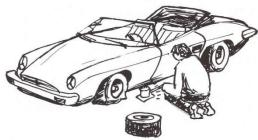

Cannot change a flat tire without a tire jack

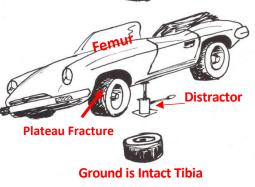

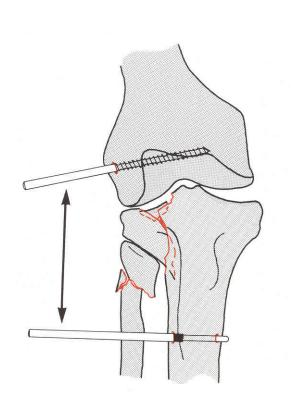

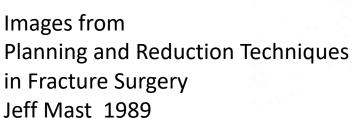

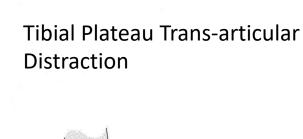

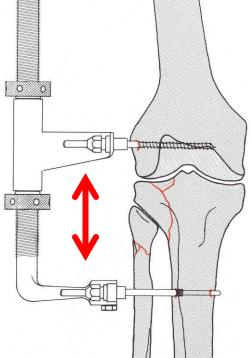

# Standard Approach Lateral Tibial Plateau

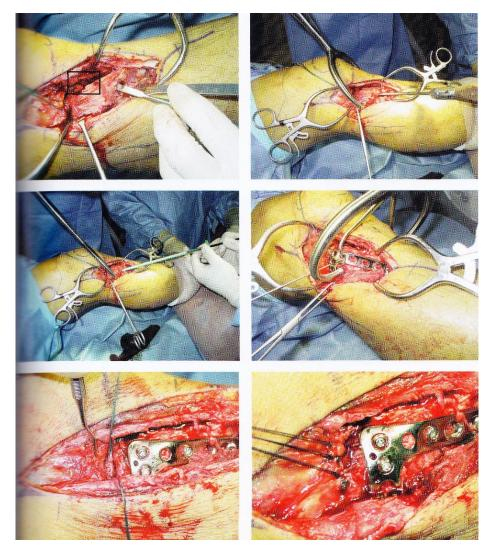

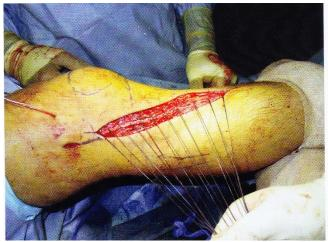

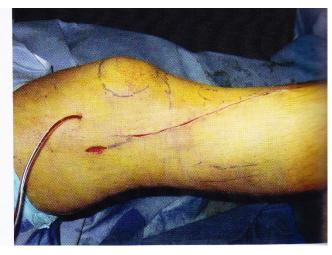

Publish standard approach to lateral plateau
Single lateral flap raised including cutting insertion of
IT band off of Gerdy's Tubercle. Tubercle is devitalized
and plate is placed on top of G. Tubercle and IT band it closed
on top of lateral plate. IT band dose not reattach to bone.
IT band attaches by scar tissue on top of plate.
May be source of "hardware pain".

# Intra-articular lateral plateau osteotomy

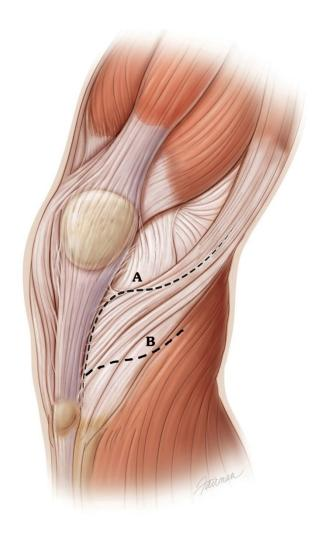

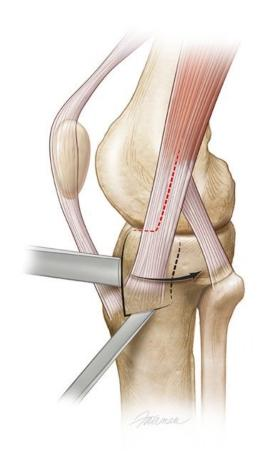



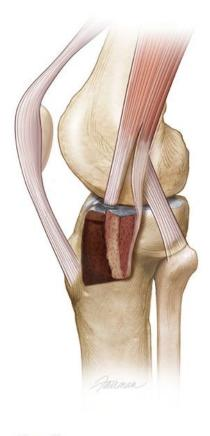

Figure 3

Johnson, EE, Timon, S, Chukwunenye, O.: Tscherne-Johnson Extensile Approach for Tibial Plateau Fractures. CORR(2013)

471:2760–2767

Tubercle is osteotomized with intra-articular joint fragment. Inferior half of IT Band maintained to fragment. Restoration of intact IT Band function with final reduction of tubercle with plate placed on top of IT Band.

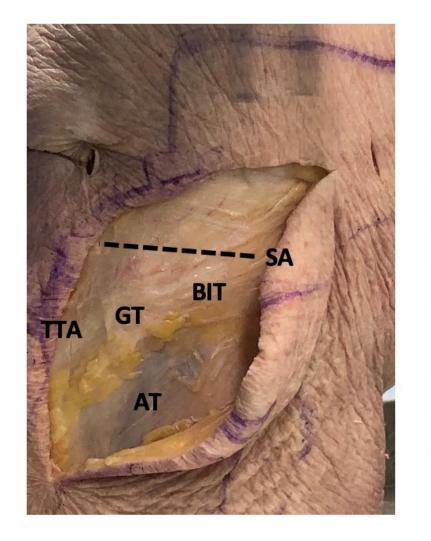

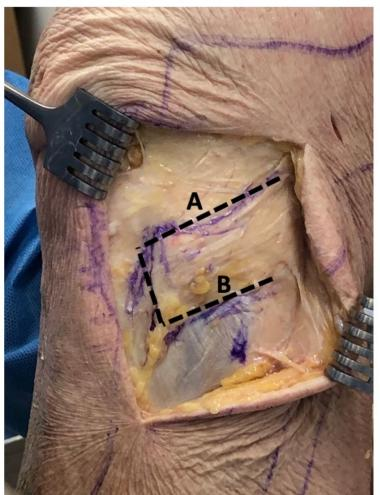

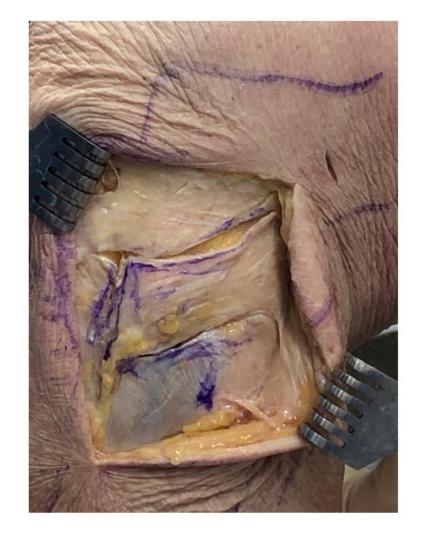

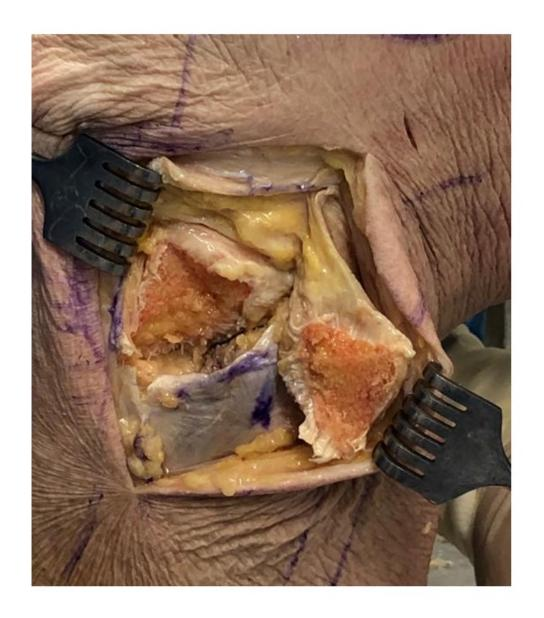

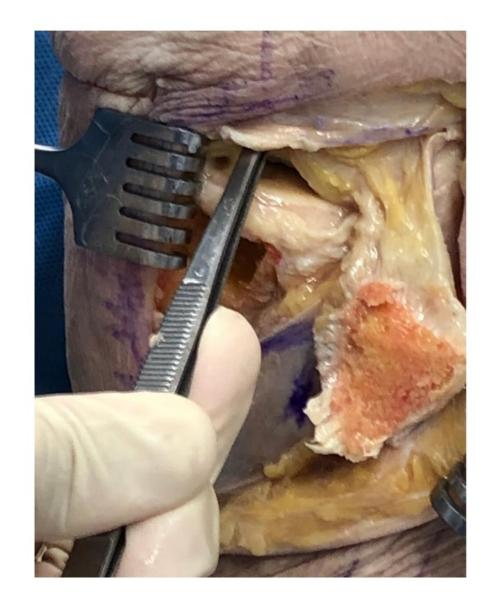

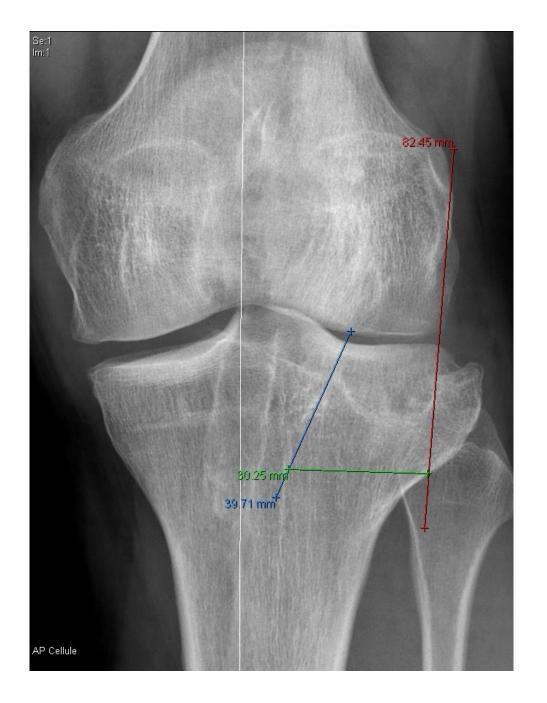

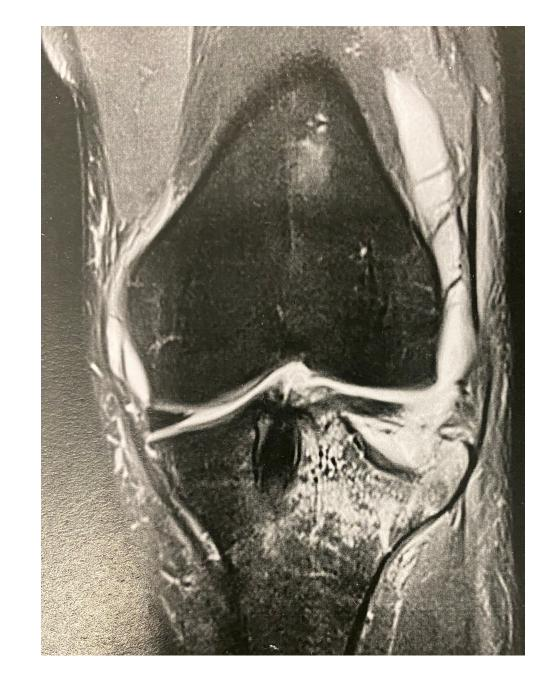

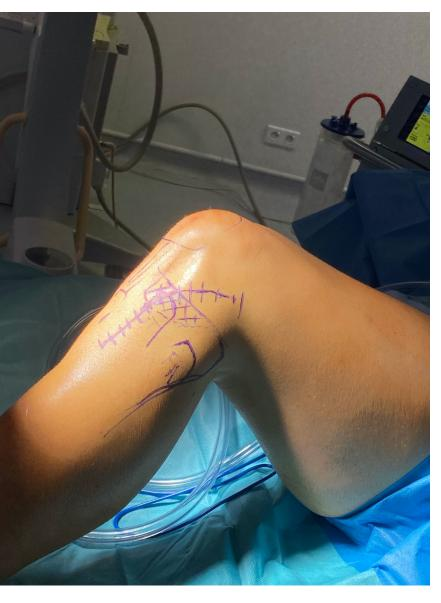

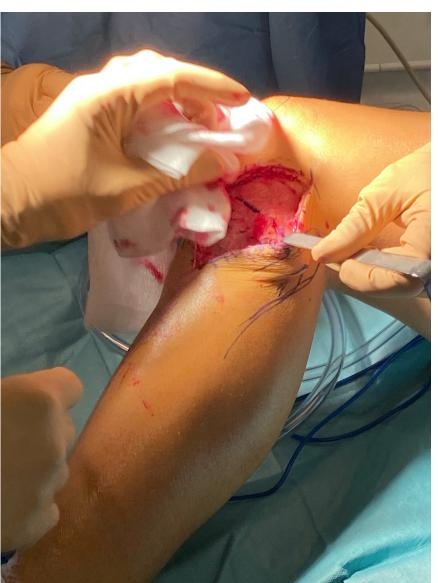

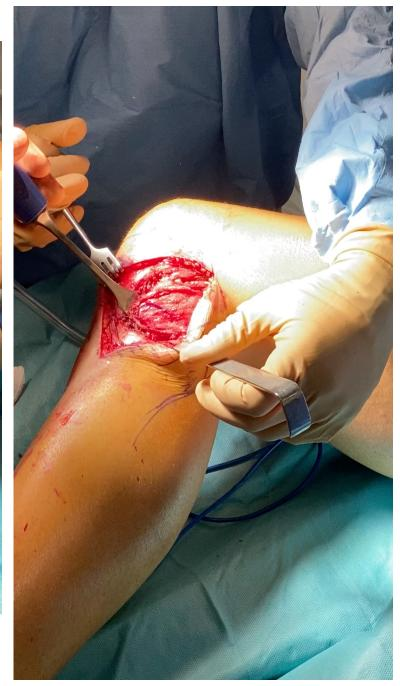

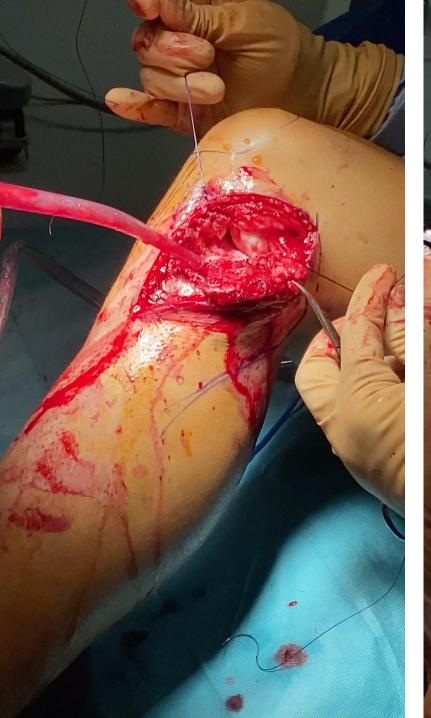

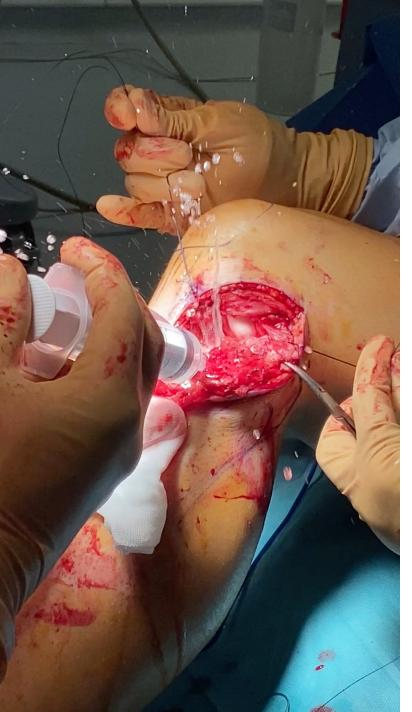

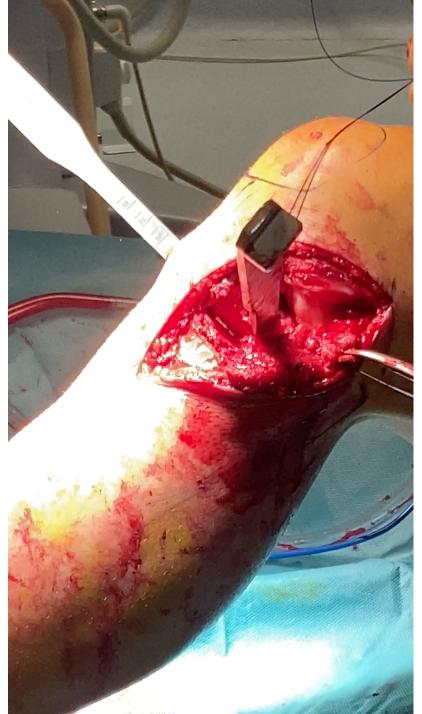

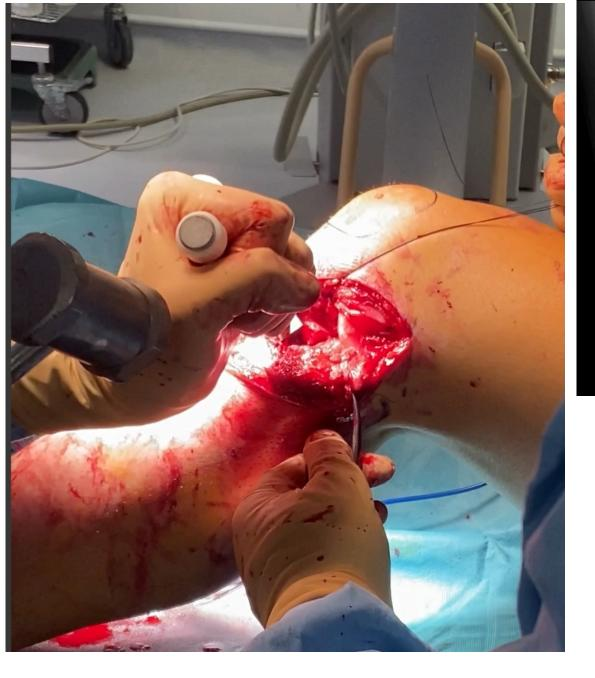

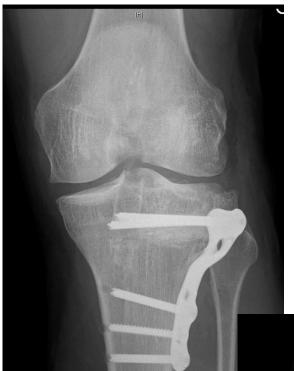

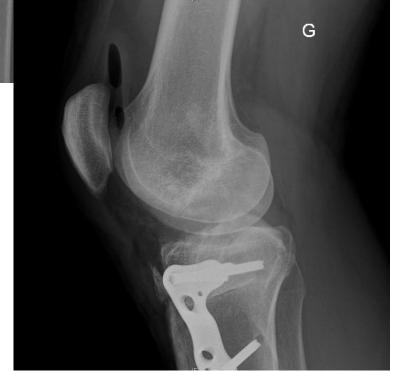



SYMPOSIUM: TSCHERNE FESTSCHRIFT

#### **Surgical Technique**

Tscherne-Johnson Extensile Approach for Tibial Plateau Fractures

Eric E. Johnson MD, Stephen Timon MD, Chukwunenye Osuji MD

In the group of 66 patients, five patients had hardware removal; two patients older than 70 years of age with preexisting knee arthritis had subsequent TKA 5 and 7 years after injury. There were no postoperative infections in this group of patients. In the group of 10 patients, one patient had a partial lateral meniscectomy for a meniscus tear 27 months after the index procedure.

# Our experience

- 19 PATIENTS 83% males
- FU 3 YEARS
- HWR 3 PTS
- NO REVISION
- NO TKA(yet)



Postop Regiment

NWB 4 WEEKS
WORK 10 WEEKS
RUN 4 MONTHS



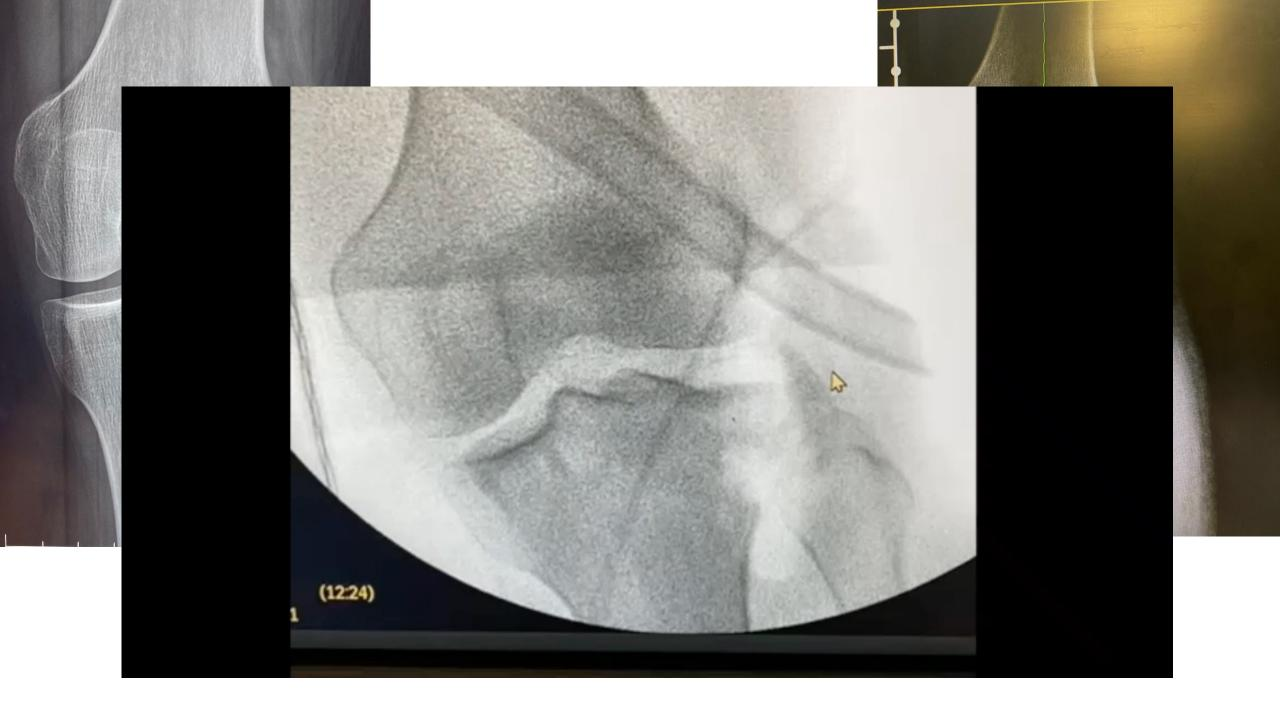

### THM

- this LAT OwHTO mostly adress traumatic cases
- helpfull way to treat intra-articular deformity
- bone graft !!!!!!
- chronic exfix might be useful

Clinical Orthopaedics and Related Research®

A Publication of The Association of Bone and Joint Surgeons®

Operative Orthopädie und Traumatologie

SYMPOSIUM: TSCHERNE FESTSCHRIFT

#### **Surgical Technique**

Tscherne-Johnson Extensile Approach for Tibial Plateau Fractures

Eric E. Johnson MD, Stephen Timon MD, Chukwunenye Osuji MD

> Int Orthop, 2016 Sep;40(9):1961-6. doi: 10.1007/s00264-015-3047-5. Epub 2015 Nov 14.

Balloon tibioplasty for reduction of depressed tibial plateau fractures: Preliminary radiographic and clinical results

```
Matthieu Ollivier <sup>1 2</sup>, Marco Turati <sup>1 2 3</sup>, Maxime Munier <sup>1 2</sup>, Alexandre Lunebourg <sup>1 2</sup>, Jean-Noel Argenson <sup>1 2</sup>, Sebastien Parratte <sup>4 5</sup>

Affiliations + expand

PMID: 26566641 DOI: 10.1007/s00264-015-3047-5
```

> Int Orthop. 2018 Dec;42(12):2915-2923. doi: 10.1007/s00264-018-3926-7. Epub 2018 Apr 7.

Fixation augmentation using calcium-phosphate bone substitute improves outcomes of complex tibial plateau fractures. A matched, cohort study

```
Matthieu Ollivier <sup>1</sup> <sup>2</sup> <sup>3</sup>, Yassine Bulaïd <sup>4</sup> <sup>5</sup> <sup>6</sup>, Christophe Jacquet <sup>4</sup> <sup>5</sup> <sup>6</sup>, Sebastien Pesenti <sup>4</sup> <sup>5</sup> <sup>6</sup>, Jean-Noel Argenson <sup>4</sup> <sup>5</sup> <sup>6</sup>, Sebastien Parratte <sup>4</sup> <sup>5</sup> <sup>6</sup>

Affiliations + expand

PMID: 29627848 DOI: 10.1007/s00264-018-3926-7
```

Korrekturosteotomie bei lateraler Tibiakopfimpression und Valgusfehlstellung

Correction of Lateral Tibial Plateau Depression and Valgus Malunion of the Proximal Tibia

René K. Marti<sup>1, 2</sup>, Gino M.M.J. Kerkhoffs<sup>1, 3</sup>, Maarten V. Rademakers<sup>1</sup>

